



SRI LAKSHMI NARAYANA INSTITUTE OF MEDICAL SCIENCES
OSUDU, AGARAM VILLAGE, VILLIANUR COMMUNE, KUDAPAKKAM POST, PUDUCHERRY - 605 502.

DEPARTMENT OF CARDIOLOGY
COLOUR DOPPLER ECHOCARDIOGRAM REPORT

NAME : [REDACTED] AL

AGE/SEX [REDACTED] F

DATE : 16.12.2024

CARDIAC DIMENSIONS

AO	25mm
LA	31mm
IVSd	9mm
LVIDd,LVIDs	35mm,22mm
LVPWd	11mm
LVEF	68%

CARDIAC CHAMBERS

RIGHT ATRIUM	NORMAL
LEFT ATRIUM	NORMAL
RIGHT VENTRICLE	NORMAL
LEFT VENTRICLE	NORMAL

CARDIAC VALVES

AORTIC VALVE	NORMAL
PULMONARY VALVE	NORMAL
MITRAL VALVE	TRIVIAL MR
TRICUSPID VALVE	NORMAL

FINAL IMPRESSION

NORMAL CARDIAC CHAMBER DIMENSIONS

NORMAL LV SYSTOLIC FUNCTION/ LVEF-68%

NO RWMA

GRADE-I LV DIASTOLIC DYSFUNCTION (E -88/A-117cm/s)

TRIVIAL MITRAL REGURGITATION

AV PEAK GRADIENT -9mmHg

NO PAH , PASP-18mmHg

NORMAL PERICARDIUM

NO THROMBUS/VEGETATION/ PULMONARY EMBOLISM

IVC (1.9cm) - PARTIALLY COLLAPSING

Dr. 


INTERVENTIONAL CARDIOLOGIST

Dr. 

Regd No. 92156

Interventional Cardiologist

Sri Lakshmi Institute of Medical Sciences
Osai Rd, Kumbakonam - 605 502.

Images report: 4 images

GE Healthcare Hospital
Ultrasound Laboratory

Name [REDACTED]
Birthdate [REDACTED]
Patient Id [REDACTED] 8
Gender [REDACTED] e
Height [REDACTED]
Weight [REDACTED]
BSA [REDACTED]
BP [REDACTED]

Date 16/12/2024
Tape [REDACTED]
Sonographer System Administrator
Referral Dr. [REDACTED]
Diagnosis Dr. [REDACTED]

Image 1

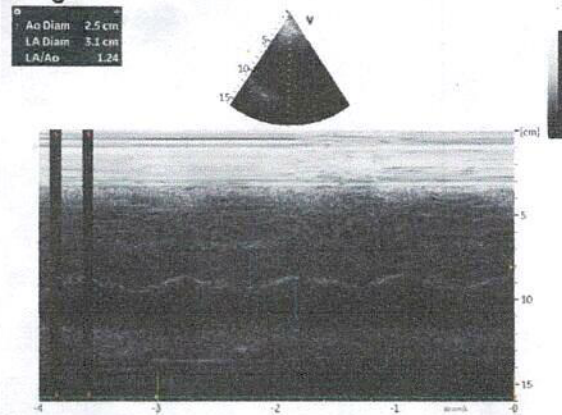

Image 2



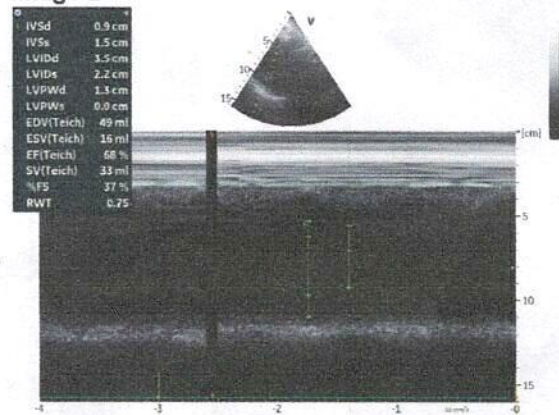

Image 3

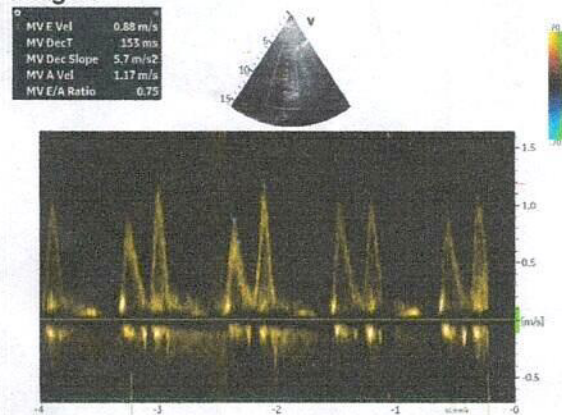

Image 4



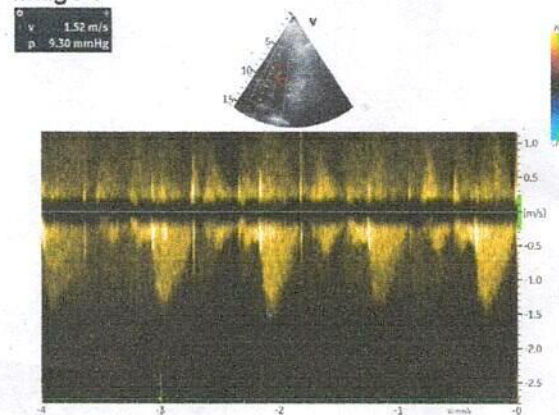

Print Date: 16/12/2024